

RESEARCH Open Access

Activated MC_{TC} mast cells infiltrate diseased lung areas in cystic fibrosis and idiopathic pulmonary fibrosis

Cecilia K Andersson¹, Annika Andersson-Sjöland², Michiko Mori², Oskar Hallgren², Annie Pardo³, Leif Eriksson¹, Leif Bjermer¹, Claes-Göran Löfdahl¹, Moises Selman⁴, Gunilla Westergren-Thorsson² and Jonas S Erjefält^{2*}

Abstract

Background: Although mast cells are regarded as important regulators of inflammation and tissue remodelling, their role in cystic fibrosis (CF) and idiopathic pulmonary fibrosis (IPF) has remained less studied. This study investigates the densities and phenotypes of mast cell populations in multiple lung compartments from patients with CF, IPF and never smoking controls.

Methods: Small airways, pulmonary vessels, and lung parenchyma were subjected to detailed immunohistochemical analyses using lungs from patients with CF (20 lung regions; 5 patients), IPF (21 regions; 7 patients) and controls (16 regions; 8 subjects). In each compartment the densities and distribution of MC_T and MC_{TC} mast cell populations were studied as well as the mast cell expression of IL-6 and TGF-β.

Results: In the alveolar parenchyma in lungs from patients with CF, MC_{TC} numbers increased in areas showing cellular inflammation or fibrosis compared to controls. Apart from an altered balance between MC_{TC} and MC_{T} cells, mast cell in CF lungs showed elevated expression of IL-6. In CF, a decrease in total mast cell numbers was observed in small airways and pulmonary vessels. In patients with IPF, a significantly elevated MC_{TC} density was present in fibrotic areas of the alveolar parenchyma with increased mast cell expression of TGF- β . The total mast cell density was unchanged in small airways and decreased in pulmonary vessels in IPF. Both the density, as well as the percentage, of MC_{TC} correlated positively with the degree of fibrosis. The increased density of MC_{TC} , as well as MC_{TC} expression of TGF- β , correlated negatively with patient lung function.

Conclusions: The present study reveals that altered mast cell populations, with increased numbers of MC_{TC} in diseased alveolar parenchyma, represents a significant component of the histopathology in CF and IPF. The mast cell alterations correlated to the degree of tissue remodelling and to lung function parameters. Further investigations of mast cells in these diseases may open for new therapeutic strategies.

Keywords: mast cell, connective tissue mast cell, cystic fibrosis, idiopathic pulmonary fibrosis, alveolar parenchyma, remodelling, fibrosis

Background

Mast cells release a vast range of cytokines, proteases and proteoglycans that can modify and direct the inflammatory response towards resolution or formation of fibrosis [1]. Mast cell-derived molecules can both modify the production and destruction of extracellular matrix as well as

promote migration and proliferation of fibroblasts *in vitro* [2-4]. Despite that mast cells have been shown to promote fibrosis in several organs [5,6], their relationship to fibrotic lesions and inflammatory foci in the lung has remained poorly studied.

The present study involves assessment of mast cells in cystic fibrosis (CF) and idiopathic pulmonary fibrosis (IPF), diseases that have peripheral lung fibrosis as a significant pathological feature. The pathophysiological events in CF are caused by mutations in the chloride channel

Full list of author information is available at the end of the article



^{*} Correspondence: Jonas.Erjefalt@med.lu.se

²Dept of Exp Medical Science, Lund University, Klinikgatan 30, 221 84 Lund, Sweden

protein, cystic fibrosis transmembrane conductance regulator (CFTR), leading to defective trans-epithelial ion transport, airway surface liquid depletion, decreased mucociliary clearance and mucus obstruction [7]. Due to these effects decreased clearance of pathogens result in chronic infections, which sustains inflammation and cause lung remodelling and fibrosis [8]. In IPF the pathology is characterised by epithelial damage, mild inflammation, formation of fibroblast foci, and excessive extracellular matrix deposition in the alveolar parenchyma [9,10].

Previous studies have reported presence of mast cells in the airways of patients with CF [11,12] and increased mast cell numbers in the airways of patients with IPF [13-15]. However, information about the distribution pattern and phenotypes of lung mast cells in these conditions is lacking. Mast cells are traditionally divided into two subtypes according to their granule content; tryptase⁺ and chymase⁺ mast cells (MC_{TC}: "connective tissue mast cells") and tryptase+ but chymase- mast cells (MC_T: "mucosal mast cells"), where the latter is the most frequent in healthy lungs [16]. Recent data suggest that the proportion of the MC_{TC} population is increased in inflammatory airway diseases like asthma and COPD [17-19], and increased chymase expression has been reported in human idiopathic interstitial pneumonia [20,21].

In the present study we hypothesised that the mast cell populations of the lung are significantly altered in CF and IPF, and that this may contribute to the pathogenesis of these disorders. The changes in MC_T and MC_{TC} populations in CF and IPF were studied by histological assessment in key lung compartments and compared to that in never-smoking control subjects. The importance of exploring several anatomical regions is underscored by the discovery that each of the MC_T and MC_{TC} population can be divided into site-specific populations unique for each anatomical compartment [22]. The use of large surgical resections allowed us to compare key compartments such as small airways and pulmonary vessels and alveolar parenchymal regions affected by severe cellular inflammation and/or parenchymal fibrosis. To get further insight into the MC_T and MC_{TC} phenotypes in CF and IPF, mast cell expression of mediators of importance in the inflammatory responses and fibrosis (IL-6 and TGF-β), were analysed in the same lung regions.

Methods

Subjects

CF was diagnosed on the basis of clinical manifestations from the lung and gastro-intestinal tract and a positive sweat test [23,24]. In 5 patients with end-stage CF, lung tissues (20 large tissue blocks) were collected in association with lung transplantation. The study also explored 21

large lung tissue blocks from 7 IPF patients, diagnosed based on established criteria [9] and confirmed by open lung biopsy. None of the IPF patients reported any environmental or occupational exposure and the patients were untreated at the time of tissue collection (see Table 1). A group with never-smoking subjects was used as controls (n = 8) [17,22]. The control tissue was obtained during lung lobectomy due to suspected lung cancer from otherwise healthy non-atopic individuals [25,26]. Only patients with solid (and typically centrally located) tumours were included and the tissue for the present analysis was collected from peripheral lung regions, as far from the tumour as possible. All CF patients and control subjects gave their written informed consent to participate in the study, which was approved by the ethics committee in Lund, Sweden (FEK 91/2006 and FEK 213/2005). The research protocol for IPF patients, who gave written informed consent to be included in the study, was approved by the Ethics Committee of the National Institute of Respiratory Diseases, Mexico. For patient characteristics, see Table 1.

Processing of Tissue and Histological Procedures

Lung tissue was dissected and sampled under controlled circumstances in a study that was designed to collect tissue from corresponding areas from each patient. To guarantee optimal antigenicity, care was taken to immerse the tissue in fixative immediately after surgical excision and multiple large tissue blocks were prepared for histological analysis. Lung tissue blocks were placed in 4% buffered formaldehyde, dehydrated, and embedded in paraffin and sequential sections was generated.

Table 1 Characteristics of patients with CF, IPF and controls

	Controls	CF	IPF
Sex (M/F, n)	2/6, 8	2/3, 5	6/1, 7
Age ^a (years)	63 (33-76)	30 (23-38)	64 (57-70)
Current smokers (y/n)	0	0	0
Ex-smokers (y/n)	0	0	3/4
Inhaled GCS (y/n)	0	5/0	0/7
Oral GCS (y/n)	0	3/2	0/7
B2 agonist (y/n)	0	5/0	0/7
Lung function			
FEV ₁ % of predicted ^a	110 (82-141)	31 (22-45)	82 (66-93)
FEV ₁ /(F)VC ^a	86 (66-121)	50 (33-84)	90 (82-99)
VC % of predicted ^a	104 (82-126)	54 (46-70)	66 (42-75)
TLC % of predicted ^a	ND	104 (79-129)	68 (51-90)
RV % of predicted ^a	ND	215 (113-318)	61 (51-101)
% TLCO SB	ND	60 (50-71)	74 (51-110)

^a Data are given as mean (range). M = male, F = female, GCS = glucocorticosteroid, FEV1 = forced expiratory volume in 1 second, VC = vital capacity. TLC = total lung capacity. RV = residual volume. TLCO = diffusing capacity for carbon monoxide, ND = not determined.

An initial screening of haematoxylin-stained sections was performed to select tissue blocks encompassing regions of fibrotic lesions, cellular inflammation, and normal tissue areas. One section per tissue block was stained with Masson's trichrome for evaluation of gross pathological changes.

Double Immunohistochemical Staining of MC_{TC} and MC_T

A previously validated double staining protocol was used for simultaneous visualisation of MC_{TC} and MC_T cells (Figure 1F) [17,22]. The staining was performed by an automated immunohistochemistry robot (Autostainer; Dako, Glostrup, Denmark) with EnVision™ G|2 Doublestain System (K5361, Dako)[17]. After rehydration and antigen retrieval, chymase-containing mast cells were detected with an mouse anti-chymase antibody (1:100, Novocastra, Newcastle upon Tyne, UK) a horse-radish peroxidase(HRP)-conjugated anti-mouse secondary antibody and the non-permeable chromogen DAB. A double stain blocking reagent (K5361, Dako) prevented further recognition of anti-chymase antibodies (by chemically destroying the antigenicity of previously applied antibodies) and the remaining MC_T subclass was visualised with an mouse anti-tryptase antibody (1:12 000, Chemicon, Temecula, CA), an alkaline phosphatase(AP)-conjugated anti-mouse secondary antibody, and Permanent Red chromogen. Sections were stained with Mayer's haematoxylin for visualisation of background.

Identification of Mast Cell-Related Molecules using Immunofluorescence

A validated triple immunofluorescence protocol [17,22] was used to simultaneously visualise the mast cell-related molecules interleukin 6 (IL-6) or transforming growth factor beta (TGF- β) together with both MC_{TC} and MC_T subtypes (Table 2). After antigen retrieval and a blocking step with 5% horse serum, the IL-6 (mouse anti-IL-6, 1:50, Novocastra) or TGF- β (mouse anti-TGF- β , 1:40, Novocastra) immunoreactivity was visualised with a horse antimouse biotinylated secondary antibody and Alexa-Flour 555-conjugated streptavidin (Molecular Probes, Oregon, USA). Next, MC_T and the MC_{TC} populations were stained with anti-tryptase and anti-chymase antibodies that were pre-labelled with AlexaF-488 fluorochrome and AlexaF-350 fluorochrome, respectively (Zenon IgG1 labelling kit, Molecular Probes).

Antibody Specificity Controls

All antibodies in the present studies have been used extensively in research and routine pathological examinations of human formalin-fixed, paraffin-embedded material; most antibodies have also been validated and certified for pathology-based diagnosis. For all immunohistochemical procedures, markers and tissues, staining was absent in sections using isotype-matched control antibodies (Dako) that were used instead of, and in the same concentration as, the primary antibody. The mouse monoclonal isotype

IgG1 and 2 controls are antibodies against Aspergillus niger glucose oxidase, an enzyme which is neither present nor inducible in mammalian tissues. The rabbit negative control immunoglobulin fraction was isolated from serum from healthy non-immunized rabbits.

Measurements

Quantification of Mast Cell Densities in Major Lung Compartments

From each section double stained for MC_T and MC_{TC}, an ultra-high resolution digital image (> 4 GB) was generated by an automated slide scanner robot equipped with a x20 microscope lens (ScanScope FL, Aperio, Vista, CA). Using virtual microscopy software (Image Scope, v10.0.36.1805, Aperio) the density of each population was quantified manually in blinded images (CF: 20 lung blocks, 4 per patient; IPF: 21 lung blocks, 3 per patient; controls: 16 blocks, 2 per patient) and related to the tissue area. After manual delineation of the each analysed compartment, the analysed tissue area was calculated through computerised image analysis (ImageScope, Aperio, Vista, CA). Each tissue section comprised > 4 cm² lung tissue and contained several small airway walls, small airway lumen, pulmonary vessel walls as well as differentially altered alveolar parenchyma, allowing for comparisons between the following key compartments; Small airways: bronchioles, defined by absence of cartilage and diameter < 2 mm. Pulmonary vessels: mid-size pulmonary arteries in the broncho/bronchiovascular axis or with an intra-acinar localisation. The number of vessels per section was related to the tissue area and a mean number of vessels/mm² per patient were calculated. Alveolar parenchyma: Due to the heterogeneity of the alveolar parenchyma in CF and IPF, each slide was assessed for mast cells in the following category of parenchyma: normal, or nearly normal parenchyma (defined as absent or minimal fibrous thickening of alveolar walls and only few scattered inflammatory cells); inflammatory parenchyma (areas with significant leukocyte infiltration, often accompanied by some alteration of alveolar structure); and fibrotic parenchyma (fibrotic lesions and regions with excessive collagen deposition, as revealed by Masson's trichrome staining in consecutive sections). Four randomly selected 0.5 mm² alveolar regions were analysed in each lung section for each category of parenchyma. The proportion (%) of the MC_{TC} subtype in each compartment was calculated according to $(MC_{TC}/[MC_{TC} + MC_{T}]) \times 100$.

Expression of Mast Cell-Related Molecules, IL-6 and TGF-β

The markers were selected to represent possible roles for mast cells in chronic inflammation (IL-6) and in the formation of fibrosis (TGF- β). Sections were analysed using NIS-elements AR 3.0 system (Nikon, Tokyo, Japan), a Nikon Eclipse 80i microscope, and a Nikon DS-Qi1Mc camera. In triple stained sections, all tryptase- and chymase-positive cells in the walls of 4 randomly selected

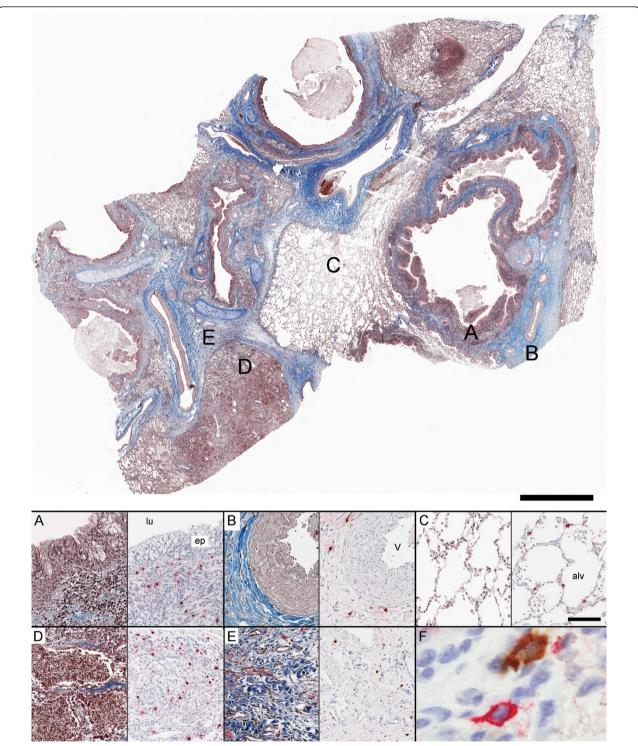

Figure 1 Representative low magnification overview of a lung section from a patient with CF, stained with Masson's trichrome staining. Panel A-E show representative micrographs in different anatomical compartments of the lung from a patient with CF: (A) small airway, (B) pulmonary vessel, (C) normal alveolar parenchyma, (D) region of inflammation in alveolar parenchyma and (E) region of fibrosis in alveolar parenchyma. Consecutive sections were used for immunohistochemical double staining of tryptase-positive mast cells (MC_T: permanent red) and chymase-positive mast cells (MC_{TC}: DAB- brown) shown to the right in each panel. F represents a close-up image (600x) of neighbouring MC_{TC} and MC_T cells. Scale bars: Overview = 2000 μ m, A-E = 100 μ m. lu: airway lumen; ep: small airway epithelium; v: pulmonary vessel; and alv: alveolar parenchyma.

Table 2 Densities and proportions of mast cell populations in different lung compartments

			Controls	CF	p-value	IPF	p-value
Small Airways (mast cell/mm²)		MC_{Tot}	357 (274-530)	89 (59-145)	0.002	357 (199-488)	0.8
		MC_T	332 (204-500)	65 (42-121)	0.002	197 (62-267)	0.004
		MC_{TC}	23 (17-73)	23 (9-74)	0.7	156 (114-249)	0.0003
		MC_{TC}	6 (4-26)	30 (13-54)	0.01	52 (42-69)	0.0003
Pulmonary Vessels (mast cell/mm²)		MC_{Tot}	217 (124-522)	30 (24-60)	0.002	132 (89-260)	0.03
		MC_T	123 (38-338)	15 (6-34)	0.002	21 (9-42)	0.0006
		MC_{TC}	89 (28-185)	18 (14-26	0.002	97 (77-223)	0.05
		MC_{TC}	46 (13-70)	59 (47-83)	0.2	84 (71-93)	0.0003
(mast cell/mm²) [*]	Normal	MC_{Tot}	28 (9-85)	58 (39-151)	0.1	65 (15-120)	0.1
		MC_T	26 (9-83)	52 (32-61)	0.2	54 (12-107)	0.2
		MC_{TC}	2 (0-6)	6 (3-90)	0.02	12 (2-16)	0.01
		MC_{TC}	5 (0-11)	18 (5-60)	0.03	17 (11-18)	0.005
	Inflam-matory	MC_{Tot}	-	96 (59-150)	0.02*	193 (74-274)	0.0006*
		MC_T	-	73 (53-115)	0.02*	88 (15-114)	0.05*
		MC_{TC}	-	7 (5-65)	0.01*	105 (59-171)	0.001*
		MC_{TC}	-	14 (4-42)	0.07*	62 (43-80)	0.001*
	Fibrotic	MC_{Tot}	-	87 (77-137)	0.006*	192 (64-327)	0.001*
		MC_T	-	70 (44-78)	0.07*	105 (11-181)	0.009*
		MC_{TC}	-	20 (10-69)	0.004*	88 (19-147)	0.001*
		MC_{TC}	-	22 (16-51)	0.004*	49 (24-82)	0.001*

Data presented as median (range). p-value is considered significant ≤ 0.05. *Denotes comparison to normal parenchyma in control subjects.

small airways, 4 pulmonary vessel walls, and 4 randomly selected 0.5-mm² alveolar regions per lung section were analysed for IL-6 and TGF- β . By subsequently dividing the number of tryptase and/or chymase cells co-positive for IL-6, TGF- β , respectively, by the total numbers of MC_T and MC_{TC}, the proportion (%) of each subtype and the total number of mast cells expressing each mast cell-related molecule were obtained.

Measurements of degree of fibrosis

The degree of fibrosis was analysed in randomly selected 0.5 mm² alveolar regions stained with Masson's trichrome, using a scoring system for fibrosis [27]. On the same slides, tissue density (per um²) of collagen was assessed by computerised image analysis using ImageScope (Aperio, Vista, CA).

Statistical Analysis

Data were analysed statistically using Mann-Whitney rank sum test for comparison between two groups using GraphPad Prism v. 5 (GraphPad Software Inc., La Jolla, CA). Data were analysed statistically using Kruskal Wallis test with Bonferroni's multiple comparisons test for comparison between three groups or more. Mast cell parameters were correlated (Spearman rank correlation test two-tailed) to lung function and degree of fibrosis for CF and IPF patients. Due to the low numbers of patients, correlation analyses were also performed on

pooled CF and IPF patients. The mean number of vessels per patient was correlated to mast cell parameters within the IPF group. For all outcomes, a p-value ≤ 0.05 was considered significant (* denotes p ≤ 0.05 , ** p < 0.01 and *** < 0.001).

Results

General histopathological description

Sections stained with Masson's trichrome revealed extensive alterations of lung structures in all CF and IPF patients (Figure 1 and 2). In CF, changes of the small airways included metaplastic and damaged epithelium, subepithelial inflammation and mucopurulent plugging (Figure 1A). The alveolar compartment was affected by structural changes, although patchy areas of normal, or nearly normal, tissue were also present (Figure 1C). Pneumonia was common, with infiltration of inflammatory cells in the alveolar walls, intra-alveolar exudate (alveoli filled with mainly neutrophils, Figure 1D) and presence of lymphoid aggregates. Fibrotic regions were present in the adventitia of small airways (Figure 1A) and pulmonary vessels (Figure 1B) and in the alveolar interstitium (Figure 1E). The pathology of the IPF patients (Figure 2) was characterised by deformation of normal lung architecture including honeycombing and formation of fibrotic and fibroblast foci. The alveolar parenchyma had widespread interstitial fibrosis, areas of infiltration of inflammatory cells (mostly

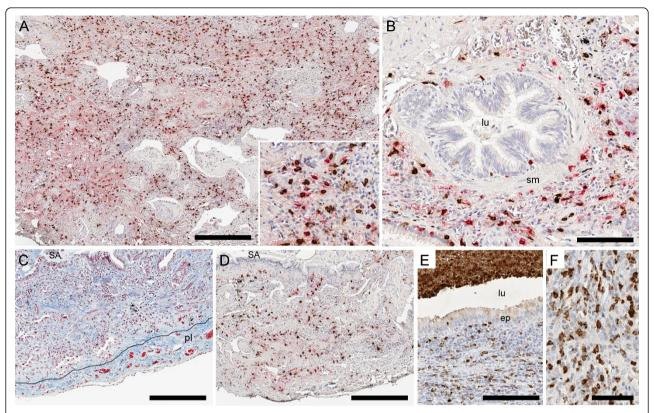

Figure 2 Representative micrographs from a patient with IPF. Panels A-B show lung section stained with immunohistochemical double staining for tryptase-positive mast cells (MC_T: permanent red) and chymase-positive mast cells (MC_{TC}: DAB- brown): alveolar parenchyma with interstitial fibrosis (A) and small airway (B). Picture C shows alveolar parenchyma with interstitial fibrosis and pulmonary pleura. High density of collagen is seen in blue with trichrome staining and picture D shows the corresponding area from a consecutive section double stained for MC_T and MC_{TC}. In picture E lung tissue from a patient with CF is shown. High density of MPO⁺ neutrophils is seen in the subepithelial tissue, in the airway lumen (E), and in the alveolar parenchyma (F). Scale bars: A, C-D = 300 μm, B and E = 100 μm and F = 50 μm. lu: airway lumen; ep: small airway epithelium; v: pulmonary vessel; pl: pleura and alv: alveolar parenchyma.

lymphocytes and mononuclear cells) as well as patchy regions of structurally normal parenchyma.

Change in Densities of MC_T and MC_{TC} populations in key anatomical compartments in CF and IPF compared to controls

Cystic Fibrosis

In patients with CF, a significant decrease in total mast cell density was observed in small airways. This reduction was due to decreased MC_T numbers whereas the density of MC_{TC} was unchanged (Figure 3A-C and Table 2). A decrease in total mast cell numbers was observed in pulmonary vessels. In this compartment, the density of MC_T and MC_{TC} decreased (Figure 3D-F and Table 2). In normal areas of the parenchyma in CF affected lungs, the total mast cell number as well as the density of MC_T was unchanged (Figure 4A-C and Table 2), however, an increase in MC_{TC} numbers was observed. The total number of mast cells was increased in fibrotic and inflammatory areas of the alveolar parenchyma in CF patients (Figure 4A and Table 2). In the inflammatory parenchyma

this was due to increased numbers of MC_T and MC_{TC} whereas only the density of the MC_{TC} population increased in fibrotic parenchyma (Figure 4B-C and Table 2). An increase in total mast cell numbers and the density of MC_T were found in the small airway lumen in CF patients (MC_{tot} : 1 0 [1-15] MC/mm^2 , and MC_T : 0 0 [1-15] MC/mm^2) compared to controls (MC_{tot} : 0 [0-1.7] MC/mm^2 , p = 0.2 and MC_T : 0 0 [1,2] MC/mm^2 , p = 0.2). No difference in the density of MC_{TC} was found between CF patients and control subjects.

Idiopathic Pulmonary Fibrosis

In small airways of IPF patients, no change in the total mast cell density was observed (Figure 2B and 3A). The preserved total mast cell numbers were a result of a decrease in MC_T density and a parallel increase in MC_{TC} density (Figure 3A-C). A significant decrease in total mast cell density due to decreased MC_T and unchanged MC_{TC} was observed in pulmonary vessels (Figure 3D-F and Table 2). In normal areas of IPF lungs, total mast cell numbers as well as the density of MC_T was unchanged while the density of MC_{TC} was increased (Figure 4A-C)

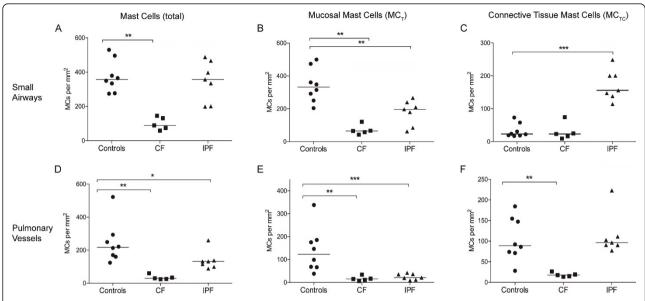

Figure 3 Total mast cell densities (A, D) and densities of each subtype, MC_T (B, E) and MC_{TC} (C, F), in lung tissue compartments of never-smoking controls and patients with CF and IPF. Data are presented as mast cells per mm² lung tissue and presented for small airways (A-C) and pulmonary vessels (D-F). Horizontal line denotes median value. Data are expressed as scatter plots where horizontal lines denote median values. Statistical differences to never-smoking controls using Mann-Whitney where * denotes p < 0.05, and ** p < 0.01.

and Table 2). In fibrotic parenchyma, a significant increase in the density of the MC_T and MC_{TC} population was detected (Figure 2A, C-D). An increase in the density of MC_{TC} population was found in the inflammatory parenchyma of IPF patients, but the number of MC_T was unchanged (Figure 4B-C and Table 2).

Relative proportion of MC_{TC}

Calculation of the MC_{TC} percentage of the total mast cell population revealed that there was a shift towards a MC_{TC} phenotype in lungs from patients with CF and IPF (Figure 5A-C). In CF, the increase in the proportion of MC_{TC} cells was found in small airways, and in normal as well as fibrotic areas of parenchyma. In IPF affected lungs, an increase in the proportion of MC_{TC} was found in small airways, pulmonary vessels as well as in normal, inflammatory and fibrotic areas of the parenchyma (Figure 5, Figure 2A-D and Table 2).

Increased mast cell expression of IL-6 and TGF- $\!\beta$ in CF and IPF lungs

The results of IL-6 and TGF- β expression are shown in Figure 6. In CF patients, the total mast cell (MC_{tot}) expression of IL-6 was increased in small airways (40 [25-75]%), pulmonary vessels (73 [48-83]%) and alveolar parenchyma (30 [20-39]%) compared to controls (small airways: 11 [0-22]%, p = 0.006; pulmonary vessels: 22 [0-73]%, p = 0.01; and alveolar parenchyma: 8 [0-56]%, p = 0.05). No difference in mast cell expression of IL-6 was observed in the IPF lungs compared to control subjects.

A significantly increased MC_{TC} expression of TGF- β was observed in all compartments analysed: IPF (small airways: 84 [75-100]%, pulmonary vessels: 100 [83-100]% and alveolar parenchyma: 100 [50-100]%) and controls (small airways: 8 [0-50]%, p = 0.0008; pulmonary vessels: 0 [0-50]%, p = 0.005; and alveolar parenchyma: 0 [0-20]%, p = 0.004). A similar increase in TGF- β expression was observed in the MC_{TC} population in CF patients.

When dividing the alveolar parenchyma of CF and IPF patients in normal, inflammatory and fibrotic regions, no difference in mast cell expression of TGF- β was found between the different types of parenchyma. The mast cell expression of IL-6 was high in seemingly normal and inflammatory regions of the parenchyma. However, IL-6 expression in mast cells was significantly lower in fibrotic parenchyma compared to normal and inflammatory regions of the CF lung parenchyma (Figure 7).

Correlation of mast cell parameters to lung function and degree of fibrosis

Some mast cell parameters correlated significantly with lung function values of the CF and IPF patients. As an example, the percentage of $MC_{\rm TC}$ in small airways correlated negatively with FEV $_{\rm 1}/VC$. Also the density of $MC_{\rm TC}$ per mm 2 in fibrotic alveolar parenchyma correlated negatively with FEV $_{\rm 1}$ % predicted (p $_{\rm s}$ = -0.83, p = 0.003). The mast cell expression of TGF- β in different compartment correlated negatively with several lung function values. There were negative correlation between the expression of TGF- β in small airways and FEV $_{\rm 1}/VC$ (p $_{\rm s}$ = -0.90,

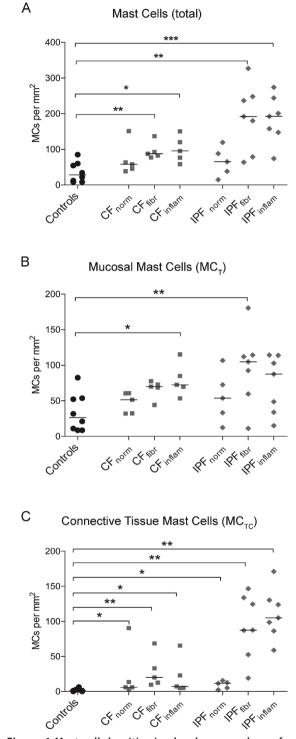

Figure 4 Mast cell densities in alveolar parenchyma from never-smoking controls and patients with CF and IPF. Data are presented as mast cells per mm² lung tissue. The total mast cell densities (A) and densities of each subtype, MC_T (B) and MC_{TC} (C), are presented in regions of normal, inflammatory and fibrotic alveolar parenchyma in each disease. Data are expressed as scatter plots where horizontal lines denote median values. Statistical differences to never-smoking controls using Mann-Whitney where * denotes p < 0.05, ** < 0.01, and *** p < 0.001.

p = 0.005) as well as between expression of TGF- β in pulmonary vessels and FEV₁ % predicted ($p_s = -0.86$, p =0.01). Within the IPF group, FEV₁/VC and the proportion of MC_T in pulmonary vessel walls correlated negatively ($r_s = -0.87$, p = 0.03). There was also a tendency for a negative correlation between FEV1 and the proportion of MC_{TC} in fibrotic parenchyma ($r_s = -0.83$, p = 0.06). In alveolar parenchyma in CF and IPF patients, the density as well as the percentage of MC_{TC} correlated positively with the degree of fibrosis ($p_s = 0.73$, p < 0.0001 and $p_s =$ 0.66, p < 0.0001, respectively) and the density of collagen $(p_s = 0.72, p < 0.0001 \text{ and } p_s = 0.68, p < 0.0001, \text{ respec-}$ tively). Since mast cells may contribute to vascular remodelling and angiogenesis, mast cell parameters were correlated to the number of vessels per patient. In IPF patients, the number of vessels/mm² and the density of MC_{TC}/mm² in fibrotic parenchyma showed a correlation of $r_s = -0.75$ and p = 0.06.

Discussion

The present study provides further insight into the mast cell involvement in CF and IPF by providing a detailed characterisation of how each of the major mast cell populations are distributed in the major lung compartments and how they relate to distinct pathologies, including fibrotic lesions. Apart from changes in densities, distribution, and expansion of MC_{TC} , both MC_{T} and MC_{TC} populations displayed an altered expression of IL-6 and TGF- β . Moreover, we show correlations between the increased density of MC_{TC} and degree of fibrosis in CF and IPF patients.

Although the present study produced clear and conclusive results, the study has some limitations that need to be discussed. All control patients in the present study were undergoing lobectomy for suspected lung cancer. Theoretically the presence of a tumour might have an effect on mast cell properties. To partly overcome this problem we analysed only lung regions collected far from the tumour, a procedure has commonly been used to collect human control tissue [25,28]. Furthermore, we compared the control tissue in the present study with a separate material of bronchial and transbronchial biopsies from completely healthy subjects and have found no differences in mast cell parameters [22,29]. Due to difficulties in obtaining the present type of immediately fixed lung tissue, the number of patients in the CF group was relatively low. Yet, many of the mast cell parameters were markedly and statistically altered in IPF and CF compared to controls. The lack of statistical differences between the study groups, however, must be interpreted with cautiousness (although we have performed a power study for the non-significant results that showed that for most parameters the power is sufficient to rule-out any clear alterations in the absence of

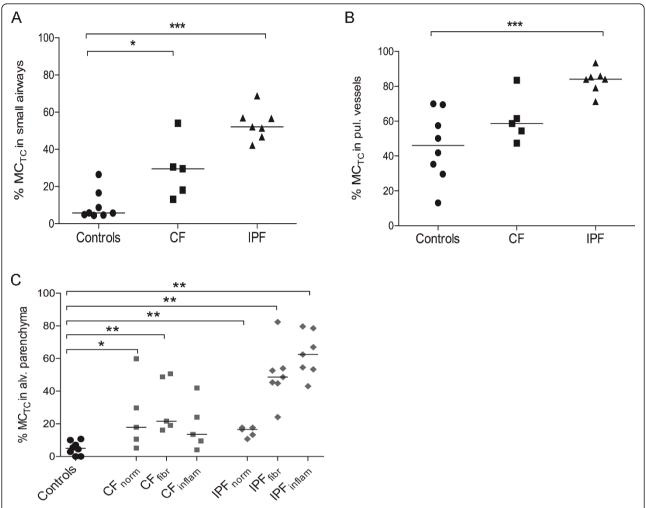

Figure 5 The proportion of MC_{TC} and MC_{TC} expressed as the percentage of MC_{TC} , in anatomical lung compartments in never-smoking controls and patients with CF and IPF. Data are presented for small airways (A), pulmonary vessels (B), and alveolar parenchyma (C). Data are presented as scatter plots, where horizontal lines denote median values. Statistical differences to never-smoking controls were analysed using Mann-Whitney and asterisks show significant difference where * denotes p < 0.05, ** < 0.01, and *** p < 0.001.

statistical differences). To partly compensate for the limited patient numbers in the present study, the strategy was indeed to, for each patient, perform a detailed characterisation of mast cells in multiple lung regions and, in addition, in each tissue block also study numerous sub-compartments subjected to different types of pathologies.

Our demonstration of a shift in the balance between the mast cell subtypes in the analysed compartments, with a several-fold increase in the percentage of the MC_{TC} subtype in fibrotic lesions represents a key finding in the present study. Similar expansion of the MC_{TC} population has also been observed in other respiratory diseases like asthma [18] and COPD [17]. The expansion of the MC_{TC} population in CF and IPF may have numerous implications in lung remodelling processes. In support of this, Hirata *et al.* [20] showed increased chymase

expression in human idiopathic interstitial pneumonia, correlated with increased numbers of IL-4 expression cells, smooth muscle cells and myofibroblasts. Furthermore, Tchougounova *et al.* [30] demonstrated a possible role for chymase in mMCP-4 knockout mice, where chymase-deficient mice developed an imbalance in extracellular matrix production. Increased chymase expression and mast cell involvement have also been demonstrated lung vascular remodelling in pulmonary hypertension [31,32]. In IPF patients, we found a tendency for a negative correlation between the number of vessels/mm² and the density of MC_{TC}.

Increased numbers of mast cells have been found in animal models of fibrosis [33,34] and mast cells have been shown to affect biochemical properties of lung fibroblast function *in vitro* [2,4,35]. Increased numbers of mast cells in patients with fibrotic lung disorders have

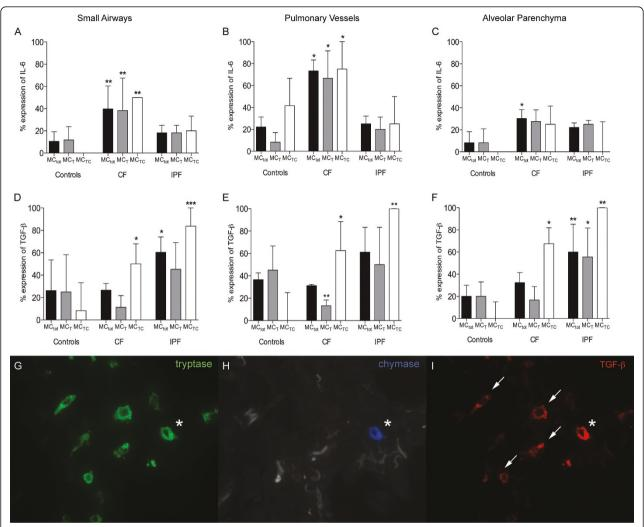

Figure 6 Expression patterns of interleukin (IL)-6 (A-C), and TGF- β (D-F) in small airways, pulmonary vessels, and alveolar parenchyma In each graph, results are shown as the percentage of total mast cells, and of MC_{TC} and MC_T subtypes that are positive for the respective mediator. Data are expressed as medians with interquartile ranges. Statistical differences to never-smoking controls were analysed using Mann-Whitney and asterisks show significant difference where * denotes p < 0.05, ** < 0.01, and *** p < 0.001. Representative micrographs of triple staining of mast cell subtypes and TGF- β (G-I). Arrows indicate tryptase and TGF- β co-localisation and * indicates co-localisation of tryptase, chymase and TGF- β .

been described by others [14,21] and some studies described a association to the degree of fibrosis [15]. Hubeau *et al*[12] found unaltered mast cell numbers in the conducting airways in CF lungs. Unfortunately, other compartments of the lung were not included in this investigation. Little is currently known regarding the recruitment mechanisms of mast cells to diseased areas of the lung [36]. Mast cell progenitor recruitment to the airways is dependent on integrins and mediated by several chemotactic factors (chemokines, leukotrienes etc.) [37-39]. For example, mast cells have been shown to adhere to airway smooth muscle via cell adhesion molecule-1 (CADM1) through activation of the CXCR3/CXCL10 axis [40,41]. This is an important filed of

research for completely elucidating the role of mast cells in disease.

Due to the differences in pathogenesis in CF and IPF, we have avoided making any direct comparisons of the two diseases. Although CF and IPF have different etiologies, the basic pathological features of the fibrotic lesions include excessive collagen deposition. Our data show that mast cells infiltrate these regions. We showed strong statistical correlations between increased densities of MC_{TC} cells, degree of fibrosis and parenchymal collagen density. These observations points toward a role for mast cells in the pathogenesis of fibrotic lesions and is further supported by our observation that expression of TGF- β , was increased in the MC_{TC} population in CF and IPF

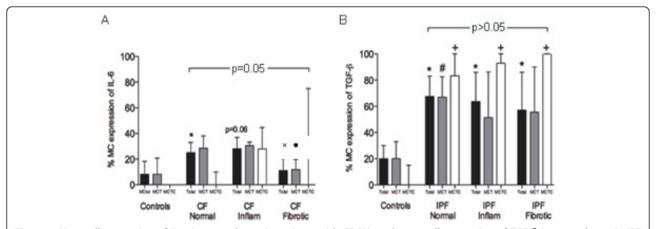

Figure 7 Mast cell expression of IL-6 in parenchyma in patients with CF (A), and mast cell expression of TGF-β in parenchyma in IPF patients (B). Overall significance for total mast cell expression in different parenchyma is shown in each picture. Significance to healthy controls is shown as: p < 0.05 for total mast cell expression (*), as well as MC_T (#) and MC_{TC} (+), and to normal CF parenchyma as: p < 0.05 for total mast cell expression (x) and MC_T (•).

lungs. The importance of TGF- β as a fibrotic agent in the lung has been widely demonstrated [42,43]. An increased expression of TGF- β has been documented during tissue remodelling in several chronic lung diseases including CF [44] and in IPF [45]. In mice and rat lungs a severe fibrotic response develops in the lung after induction of active TGF- β [46,47]. Injuries of human lung tissue induced by different stimuli including bacteria lead to an induction of TGF- β , which plays a key role in mediating tissue remodelling and repair. TGF- β , when expressed in the airways stimulates fibroblasts to produce extracellular matrix proteins [43,48].

Mast cells in CF and IPF lungs may also participate in inflammatory events. Although lung tissue in both CF and IPF lungs contained such areas, the nature of the inflammation was different. In accordance with the published literature, IPF lungs showed scattered areas with mild chronic inflammation with lymphocyte and mononuclear cell infiltrations, whereas CF lungs displayed a neutrophilic inflammation with signs of on going tissue destruction. The pro-inflammatory cytokine IL-6 was selected as an indicator of an "inflammatory" mast cell phenotype in this study. In CF lungs, both MC_T and MC_{TC} populations show elevated expression of IL-6 in all compartments investigated. IL-6 is a multifunctional regulator of immune and inflammatory processes [49] and is a potent chemoattractant for neutrophils. In rat peritoneal mast cells it has been demonstrated that LPS, released from gram negative bacteria, induce IL-6 activation in absence of classical degranulation [50]. Therefore, during bacterial infections, a hallmark of CF, mast cells could via TLR receptors act as a source of IL-6 and other pro-inflammatory cytokines such as IL-1, IL-8, and GRO-α. The lower expression of IL-6 in IPF could indicate less active inflammation and lack of bacterial infections.

In the present study the density change of mast cell populations and altered MC_{TC}/MC_T balance was in the lung parenchyma restricted to areas affected by either fibrosis or cellular inflammation. Mast cells co-cultured with fibroblasts have been shown to induce collagen synthesis and stimulate fibroblast proliferation [2,4,35]. In relevance to the present study, co culturing of mast cells and fibroblasts induced a change in mast cell phenotypes, from MC_T to MC_{TC} [4]. This may indicate that the contact between mast cells and fibroblasts activate the cells involved, inducing processes leading to fibrosis and that MC_{TC} plays an important role in this process. However, the elevated expression of mast cell IL-6 and TGF-β was present also in seemingly normal regions of the diseased lung. This observation suggests that, in the case of IPF, mast cells acquire a pro-fibrotic, high TGF-β expressing phenotype even prior to the formation of fibrotic regions. Similarly, in CF the elevated IL-6 expression in less affected regions suggests that mast cell activation in this disease may take place early in the pathogenesis. In support of this, based on findings of increased lung mast cell numbers already in CF foetuses, it has been speculated that mast cells may participate even in the initiation of the inflammation and lung histopathology in CF [51].

Medical treatment might have contributed to the change in MC_{TC}/MC_{T} proportion observed in the CF patients. Steroids have been demonstrated to reduce mast cell numbers and mainly affect the MC_{T} population in various compartments of the lung [52]. All CF, but none of the IPF patients included in the study were treated with inhaled steroids and most of them with oral steroids. In CF patients this could be one explanation to the decrease in cell numbers in small airways and pulmonary vessels, accessible to steroids. However, the almost extinct mucosal mast cells in pulmonary vessels

in CF may have other causes since a similarly robust reduction was seen in the untreated IPF patients. Regardless of treatment, increased mast cell numbers, particularly the MC_{TC} population, in fibrotic and inflammatory region of the alveolar parenchyma was demonstrated in both CF and IPF patients. This might be explained by a particularly strong mast cell promoting milieu in the diseased parenchyma.

Conclusions

In conclusion, the present study has demonstrated that increased numbers of altered MC_T and MC_{TC} mast cells infiltrate diseased regions of CF and IPF lungs. These results thus identify mast cell alterations as a significant and distinct part of the histopathology in CF and IPF. With mast cells being capable of participating in a both pro- and anti- inflammatory and fibrotic processes, explorations of the role of mast cells in CF and IPF lungs emerges as an important field of research for identifying novel strategies to combat these disorders.

Acknowledgements

We thank Karin Jansner and Britt-Marie Nilsson for skilful technical assistance with tissue processing, and immunohistochemical staining. Funding: The Heart & Lung Foundation, Sweden, The Swedish Medical Research Council, The Swedish Asthma and Allergy Associations Research Foundation, and The Crafoord Foundation.

Author details

¹Dept of Respiratory Medicine and Allergology, Lund University, Klinikgatan 30, 221 84 Lund, Sweden. ²Dept of Exp Medical Science, Lund University, Klinikgatan 30, 221 84 Lund, Sweden. ³Faculty of Sciences, Universidad Nacional Autónoma de México, Avenida Universidad 3000; CP 04510 Mexico DF, México. ⁴Instituto Nacional de Enfermedades Respiratorias "Ismael Cosío Villegas", Tlalpan 4502; CP 14080, México DF, México.

Authors' contributions

All authors have read and approved the final manuscript. CA contributed to the study design, data analysis, data collection, data interpretation, figures and writing of the manuscript. AA contributed to the study design, data interpretation, and writing of the manuscript. MM contributed to tissue collection and interpretation of the data. OH contributed to tissue collection, data interpretation and writing of the manuscript. AP contributed to the tissue collection, data interpretation and writing of the manuscript. LE contributed to the study design and data interpretation. LB supervised the study, contributed to data interpretation and writing of the manuscript. CL contributed to data interpretation and writing of the manuscript. MS contributed to the tissue collection, data interpretation and writing of the manuscript. SW contributed to the tissue collection, data interpretation and writing of the manuscript. JE supervised the study, contributed to study design, literature search, data interpretation and writing of the manuscript.

Competing interests

The authors declare that they have no competing interests.

Received: 1 June 2011 Accepted: 20 October 2011 Published: 20 October 2011

References

 Nilsson G, Costa J, Metcalfe D: Mast cells and basophils. 3 edition. Philadelphia: Lippincott Williams and Wilkins; 1999.

- Garbuzenko E, Berkman N, Puxeddu I, Kramer M, Nagler A, Levi-Schaffer F: Mast cells induce activation of human lung fibroblasts in vitro. Exp Lung Res 2004. 30:705-721.
- Levi-Schaffer F, Rubinchik E: Mast cell/fibroblast interactions. Clin Exp Allergy 1994, 24:1016-1021.
- Rubinchik E, Levi-Schaffer F: Mast cells and fibroblasts: two interacting cells. Int J Clin Lab Res 1994, 24:139-142.
- Batlle M, Perez-Villa F, Lazaro A, Garcia-Pras E, Ramirez J, Ortiz J, Orus J, Roque M, Heras M, Roig E: Correlation between mast cell density and myocardial fibrosis in congestive heart failure patients. *Transplant Proc* 2007, 39:2347-2349.
- Ozbilgin MK, Inan S: The roles of transforming growth factor type beta3 (TGF-beta3) and mast cells in the pathogenesis of scleroderma. Clin Rheumatol 2003, 22:189-195.
- Davis PB, Drumm M, Konstan MW: Cystic fibrosis. Am J Respir Crit Care Med 1996, 154:1229-1256.
- Ratjen FA: Cystic fibrosis: pathogenesis and future treatment strategies. Respir Care 2009. 54:595-605.
- American Thoracic Society/European Respiratory Society International Multidisciplinary Consensus Classification of the Idiopathic Interstitial Pneumonias. This joint statement of the American Thoracic Society (ATS), and the European Respiratory Society (ERS) was adopted by the ATS board of directors, June 2001 and by the ERS Executive Committee, June 2001. Am J Respir Crit Care Med 2002, 165:277-304.
- Andersson-Sjoland A, de Alba CG, Nihlberg K, Becerril C, Ramirez R, Pardo A, Westergren-Thorsson G, Selman M: Fibrocytes are a potential source of lung fibroblasts in idiopathic pulmonary fibrosis. Int J Biochem Cell Biol 2008, 40:2129-2140.
- 11. Henderson WR Jr, Chi EY: Degranulation of cystic fibrosis nasal polyp mast cells. *J Pathol* 1992, **166**:395-404.
- Hubeau C, Lorenzato M, Couetil JP, Hubert D, Dusser D, Puchelle E, Gaillard D: Quantitative analysis of inflammatory cells infiltrating the cystic fibrosis airway mucosa. Clin Exp Immunol 2001, 124:69-76.
- 13. Fortoul TI, Barrios R: Mast cells and idiopathic lung fibrosis. Arch Invest Med (Mex) 1990, 21:5-10.
- Hunt LW, Colby TV, Weiler DA, Sur S, Butterfield JH: Immunofluorescent staining for mast cells in idiopathic pulmonary fibrosis: quantification and evidence for extracellular release of mast cell tryptase. *Mayo Clin Proc* 1992, 67:941-948.
- Pesci A, Bertorelli G, Gabrielli M, Olivieri D: Mast cells in fibrotic lung disorders. Chest 1993, 103:989-996.
- 16. Metcalfe DD, Baram D, Mekori YA: Mast cells. Physiol Rev 1997, 77:1033-1079.
- Andersson CK, Mori M, Bjermer L, Lofdahl CG, Erjefalt JS: Alterations in lung mast cell populations in patients with chronic obstructive pulmonary disease. Am J Respir Crit Care Med 2010, 181:206-217.
- Balzar S, Chu HW, Strand M, Wenzel S: Relationship of small airway chymase-positive mast cells and lung function in severe asthma. Am J Respir Crit Care Med 2005, 171:431-439.
- Zanini A, Chetta A, Saetta M, Baraldo S, D'Ippolito R, Castagnaro A, Neri M, Olivieri D: Chymase-positive mast cells play a role in the vascular component of airway remodeling in asthma. J Allergy Clin Immunol 2007, 120:329-333.
- Hirata K, Sugama Y, Ikura Y, Ohsawa M, Inoue Y, Yamamoto S, Kitaichi M, Ueda M: Enhanced mast cell chymase expression in human idiopathic interstitial pneumonia. *Int J Mol Med* 2007, 19:565-570.
- Kawanami O, Ferrans VJ, Fulmer JD, Crystal RG: Ultrastructure of pulmonary mast cells in patients with fibrotic lung disorders. Laboratory investigation; a journal of technical methods and pathology 1979, 40:717-734.
- 22. Andersson CK, Mori M, Bjermer L, Lofdahl CG, Erjefalt JS: **Novel site-specific** mast cell subpopulations in the human lung. *Thorax* 2009, **64**:297-305.
- De Boeck K, Wilschanski M, Castellani C, Taylor C, Cuppens H, Dodge J, Sinaasappel M: Cystic fibrosis: terminology and diagnostic algorithms. Thorax 2006, 61:627-635.
- Farrell PM, Rosenstein BJ, White TB, Accurso FJ, Castellani C, Cutting GR, Durie PR, Legrys VA, Massie J, Parad RB, et al: Guidelines for diagnosis of cystic fibrosis in newborns through older adults: Cystic Fibrosis Foundation consensus report. J Pediatr 2008, 153:S4-S14.
- Baraldo S, Turato G, Badin C, Bazzan E, Beghe B, Zuin R, Calabrese F, Casoni G, Maestrelli P, Papi A, et al: Neutrophilic infiltration within the airway smooth muscle in patients with COPD. Thorax 2004, 59:308-312.

- Finkelstein R, Fraser RS, Ghezzo H, Cosio MG: Alveolar inflammation and its relation to emphysema in smokers. Am J Respir Crit Care Med 1995, 152:1666-1672.
- Ashcroft T, Simpson JM, Timbrell V: Simple method of estimating severity of pulmonary fibrosis on a numerical scale. J Clin Pathol 1988, 41:467-470.
- Grashoff WF, Sont JK, Sterk PJ, Hiemstra PS, de Boer WI, Stolk J, Han J, van Krieken JM: Chronic obstructive pulmonary disease: role of bronchiolar mast cells and macrophages. Am J Pathol 1997, 151:1785-1790.
- Andersson CK, Bergqvist A, Mori M, Mauad T, Bjermer L, Erjefalt JS: Mast cell-associated alveolar inflammation in patients with atopic uncontrolled asthma. J Allergy Clin Immunol 2011, 127:905-912 e907.
- Tchougounova E, Lundequist A, Fajardo I, Winberg JO, Abrink M, Pejler G: A key role for mast cell chymase in the activation of pro-matrix metalloprotease-9 and pro-matrix metalloprotease-2. J Biol Chem 2005, 280:9291-9296.
- Hoffmann J, Yin J, Kukucka M, Yin N, Saarikko I, Sterner-Kock A, Fujii H, Leong-Poi H, Kuppe H, Schermuly RT, Kuebler WM: Mast cells promote lung vascular remodelling in pulmonary hypertension. The European respiratory journal: official journal of the European Society for Clinical Respiratory Physiology 2011, 37:1400-1410.
- 32. Montani D, Perros F, Gambaryan N, Girerd B, Dorfmuller P, Price LC, Huertas A, Hammad H, Lambrecht B, Simonneau G, et al: C-kit-positive cells accumulate in remodeled vessels of idiopathic pulmonary arterial hypertension. American journal of respiratory and critical care medicine 2011, 184:116-123
- Goto T, Befus D, Low R, Bienenstock J: Mast cell heterogeneity and hyperplasia in bleomycin-induced pulmonary fibrosis of rats. Am Rev Respir Dis 1984, 130:797-802.
- Suzuki N, Horiuchi T, Ohta K, Yamaguchi M, Ueda T, Takizawa H, Hirai K, Shiga J, Ito K, Miyamoto T: Mast cells are essential for the full development of silica-induced pulmonary inflammation: a study with mast cell-deficient mice. American journal of respiratory cell and molecular biology 1993, 9:475-483.
- Heard BE, Dewar A, Corrin B: Apposition of fibroblasts to mast cells and lymphocytes in normal human lung and in cryptogenic fibrosing alveolitis. Ultrastructure and cell perimeter measurements. The Journal of pathology 1992, 166:303-310.
- Siddiqui S, Hollins F, Saha S, Brightling CE: Inflammatory cell microlocalisation and airway dysfunction: cause and effect? The European respiratory journal: official journal of the European Society for Clinical Respiratory Physiology 2007, 30:1043-1056.
- Abonia JP, Hallgren J, Jones T, Shi T, Xu Y, Koni P, Flavell RA, Boyce JA, Austen KF, Gurish MF: Alpha-4 integrins and VCAM-1, but not MAdCAM-1, are essential for recruitment of mast cell progenitors to the inflamed lung. Blood 2006, 108:1588-1594.
- Hallgren J, Gurish MF: Mast cell progenitor trafficking and maturation. Adv Exp Med Biol 2011, 716:14-28.
- Weller CL, Collington SJ, Brown JK, Miller HR, Al-Kashi A, Clark P, Jose PJ, Hartnell A, Williams TJ: Leukotriene B4, an activation product of mast cells, is a chemoattractant for their progenitors. The Journal of experimental medicine 2005, 201:1961-1971.
- Brightling CE, Ammit AJ, Kaur D, Black JL, Wardlaw AJ, Hughes JM, Bradding P: The CXCL10/CXCR3 axis mediates human lung mast cell migration to asthmatic airway smooth muscle. American journal of respiratory and critical care medicine 2005, 171:1103-1108.
- 41. Kaur D, Saunders R, Hollins F, Woodman L, Doe C, Siddiqui S, Bradding P, Brightling C: Mast cell fibroblastoid differentiation mediated by airway smooth muscle in asthma. *Journal of immunology* 2010, **185**:6105-6114.
- 42. Bartram U, Speer CP: The role of transforming growth factor beta in lung development and disease. *Chest* 2004, **125**:754-765.
- 43. Camoretti-Mercado B, Solway J: Transforming growth factor-beta1 and disorders of the lung. Cell Biochem Biophys 2005, 43:131-148.
- Wojnarowski C, Frischer T, Hofbauer E, Grabner C, Mosgoeller W, Eichler I, Ziesche R: Cytokine expression in bronchial biopsies of cystic fibrosis patients with and without acute exacerbation. Eur Respir J 1999, 14:1136-1144.
- Khalil N, O'Connor R: Idiopathic pulmonary fibrosis: current understanding of the pathogenesis and the status of treatment. CMAJ 2004 171:153-160
- 46. Ask K, Bonniaud P, Maass K, Eickelberg O, Margetts PJ, Warburton D, Groffen J, Gauldie J, Kolb M: **Progressive pulmonary fibrosis is mediated**

- by TGF-beta isoform 1 but not TGF-beta3. Int J Biochem Cell Biol 2008, 40:484-495
- Sime PJ, Marr RA, Gauldie D, Xing Z, Hewlett BR, Graham FL, Gauldie J: Transfer of tumor necrosis factor-alpha to rat lung induces severe pulmonary inflammation and patchy interstitial fibrogenesis with induction of transforming growth factor-beta1 and myofibroblasts. Am J Pathol 1998, 153:825-832.
- Sheppard D: Transforming growth factor beta: a central modulator of pulmonary and airway inflammation and fibrosis. Proc Am Thorac Soc 2006. 3:413-417.
- Gabay C: Interleukin-6 and chronic inflammation. Arthritis Res Ther 2006, 8(Suppl 2):S3.
- Leal-Berumen I, Conlon P, Marshall JS: IL-6 production by rat peritoneal mast cells is not necessarily preceded by histamine release and can be induced by bacterial lipopolysaccharide. J Immunol 1994, 152:5468-5476.
- Hubeau C, Puchelle E, Gaillard D: Distinct pattern of immune cell population in the lung of human fetuses with cystic fibrosis. J Allergy Clin Immunol 2001. 108:524-529.
- Bentley AM, Hamid Q, Robinson DS, Schotman E, Meng Q, Assoufi B, Kay AB, Durham SR: Prednisolone treatment in asthma. Reduction in the numbers of eosinophils, T cells, tryptase-only positive mast cells, and modulation of IL-4, IL-5, and interferon-gamma cytokine gene expression within the bronchial mucosa. Am J Respir Crit Care Med 1996, 153:551-556.

doi:10.1186/1465-9921-12-139

Cite this article as: Andersson *et al.*: Activated MC_{TC} mast cells infiltrate diseased lung areas in cystic fibrosis and idiopathic pulmonary fibrosis. *Respiratory Research* 2011 **12**:139.

Submit your next manuscript to BioMed Central and take full advantage of:

- Convenient online submission
- Thorough peer review
- No space constraints or color figure charges
- Immediate publication on acceptance
- Inclusion in PubMed, CAS, Scopus and Google Scholar
- Research which is freely available for redistribution

Submit your manuscript at www.biomedcentral.com/submit

